L.METGE

Homme, 65 ans

Suivi professionnel d'exposition à l'amiante













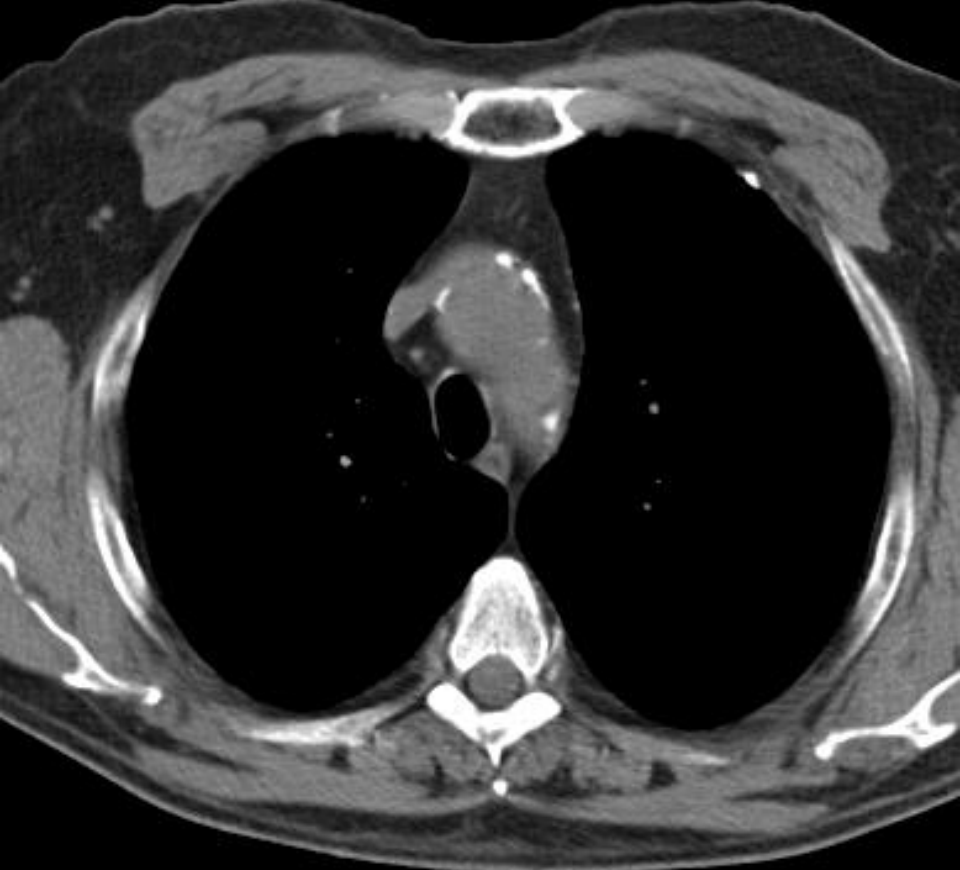

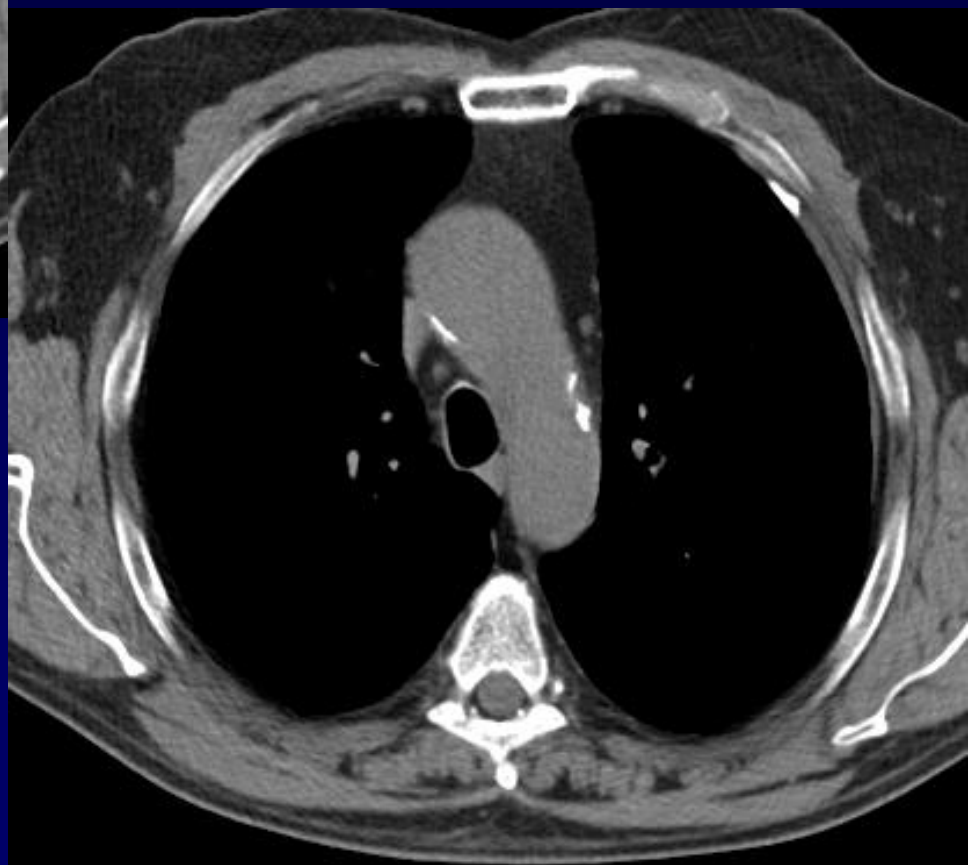

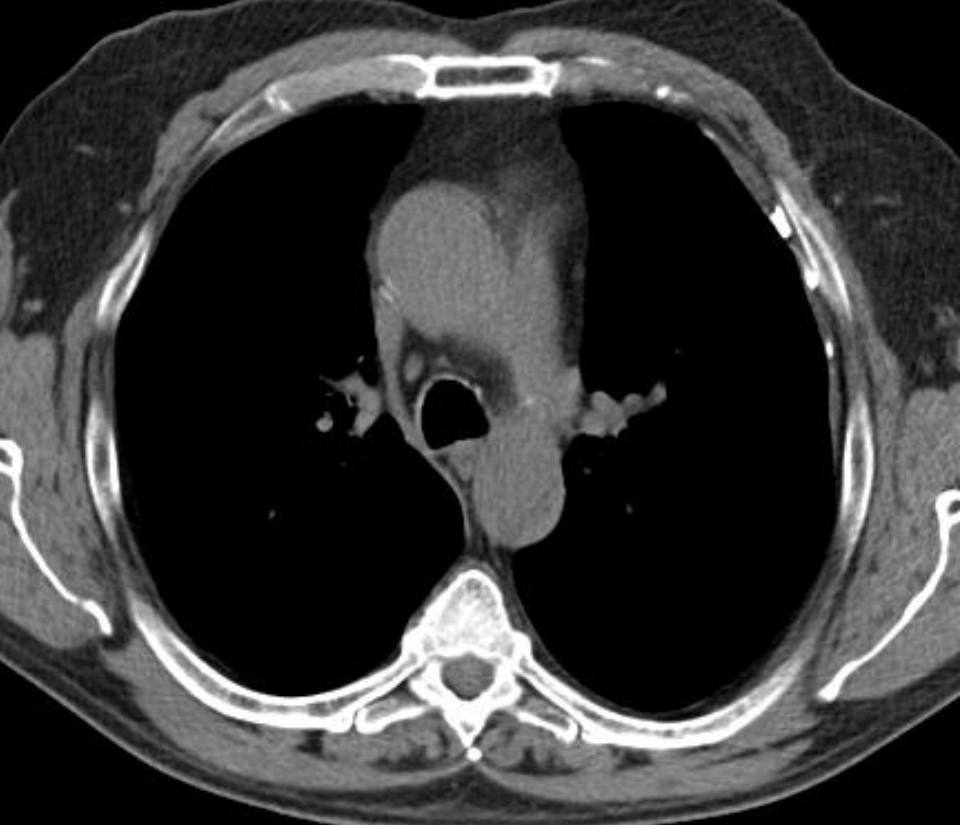

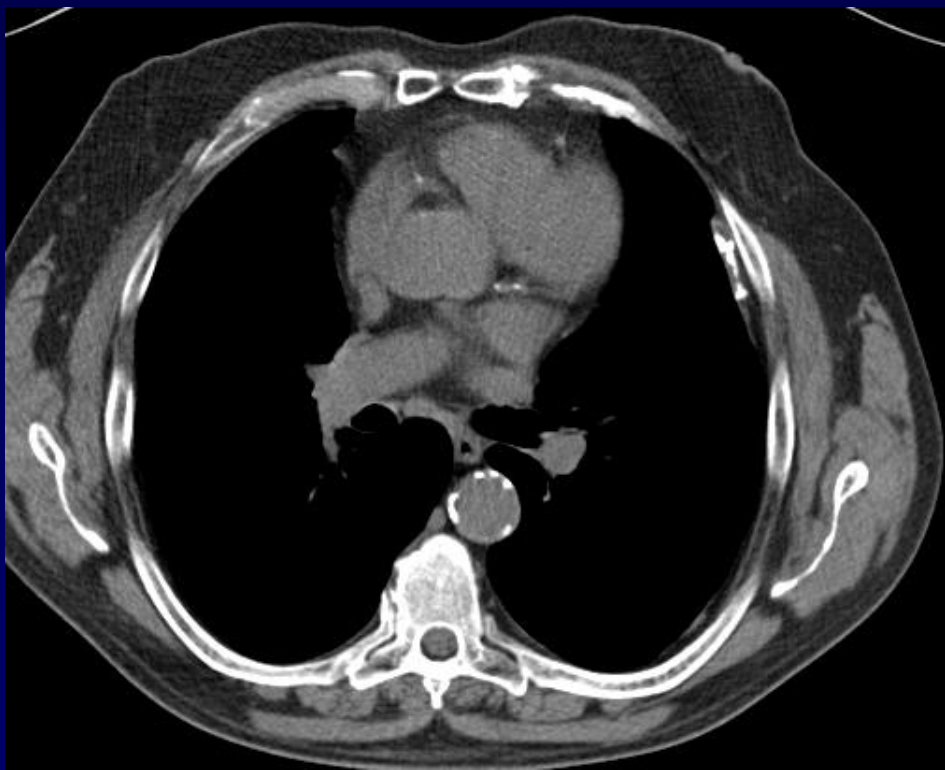

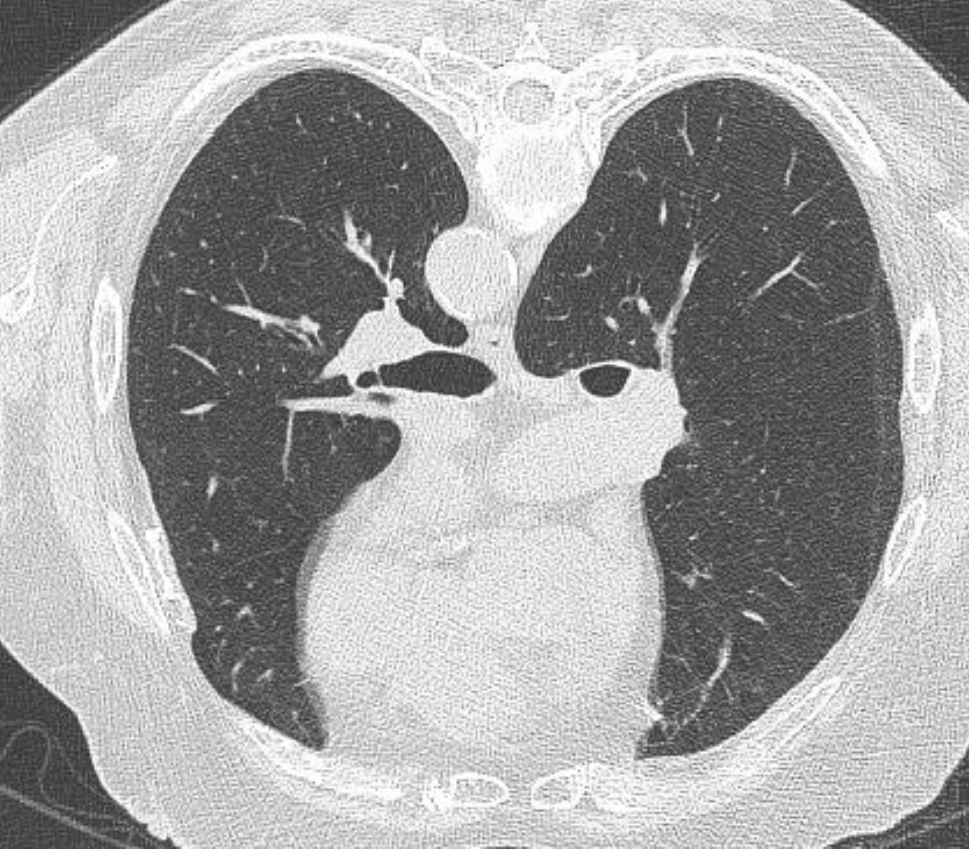

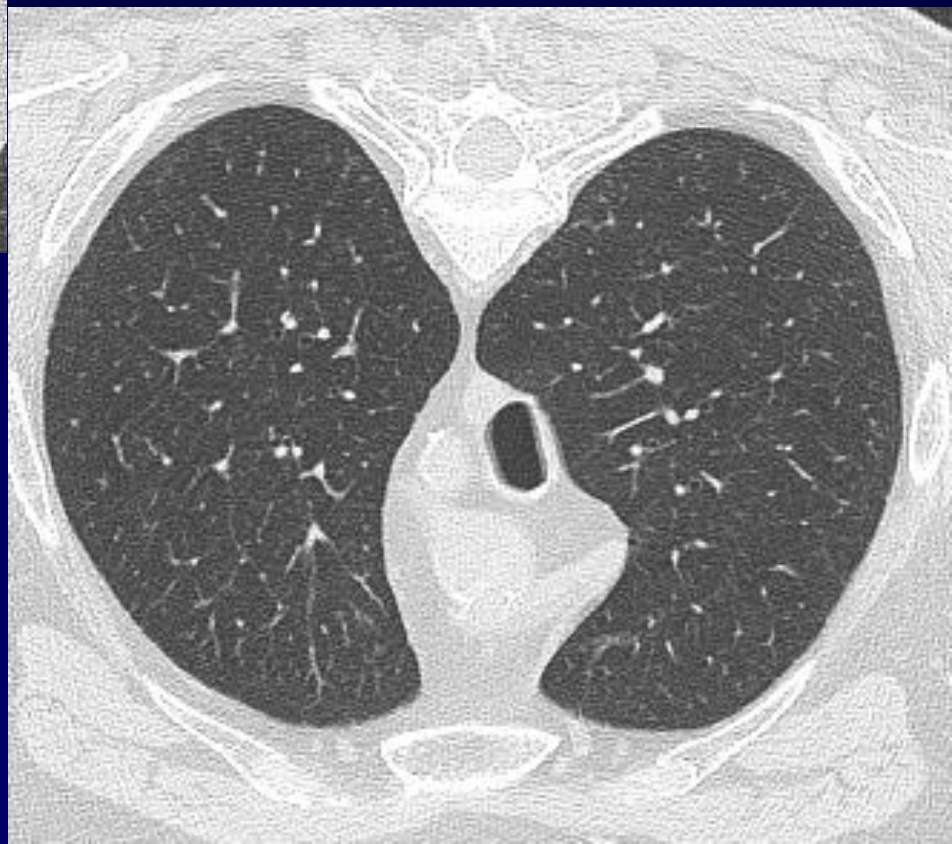

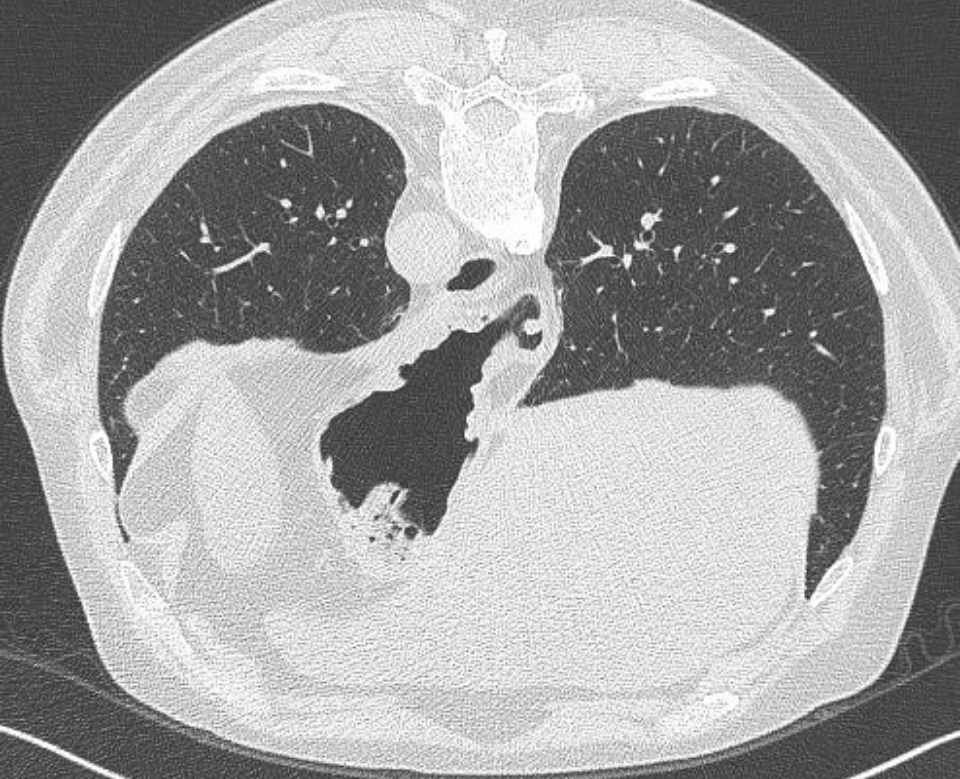

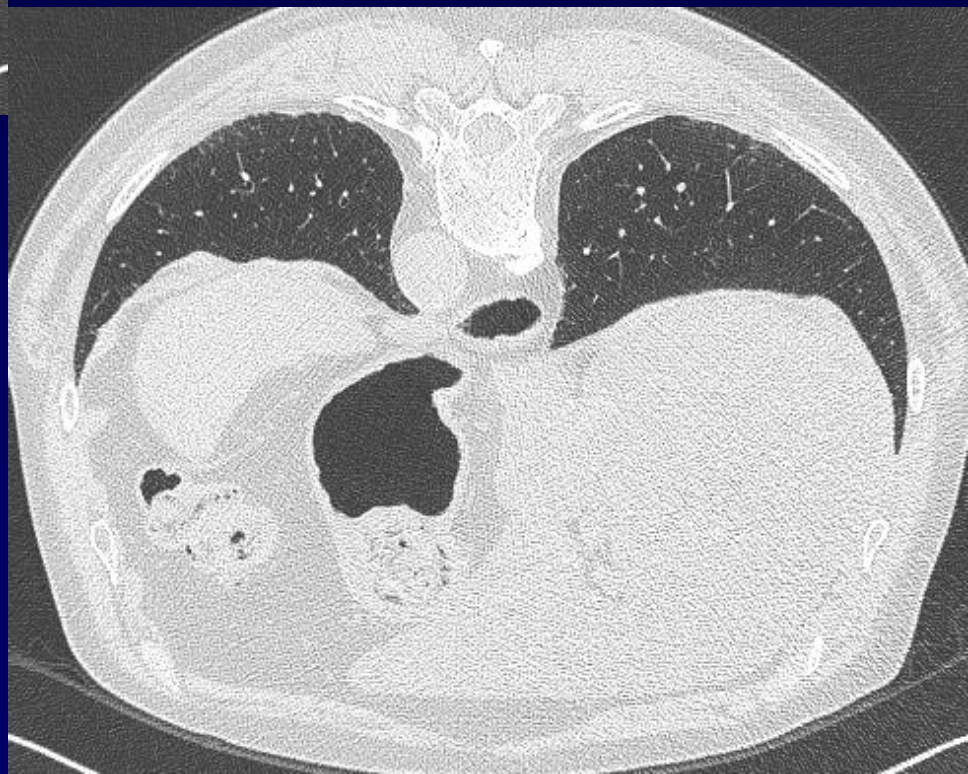

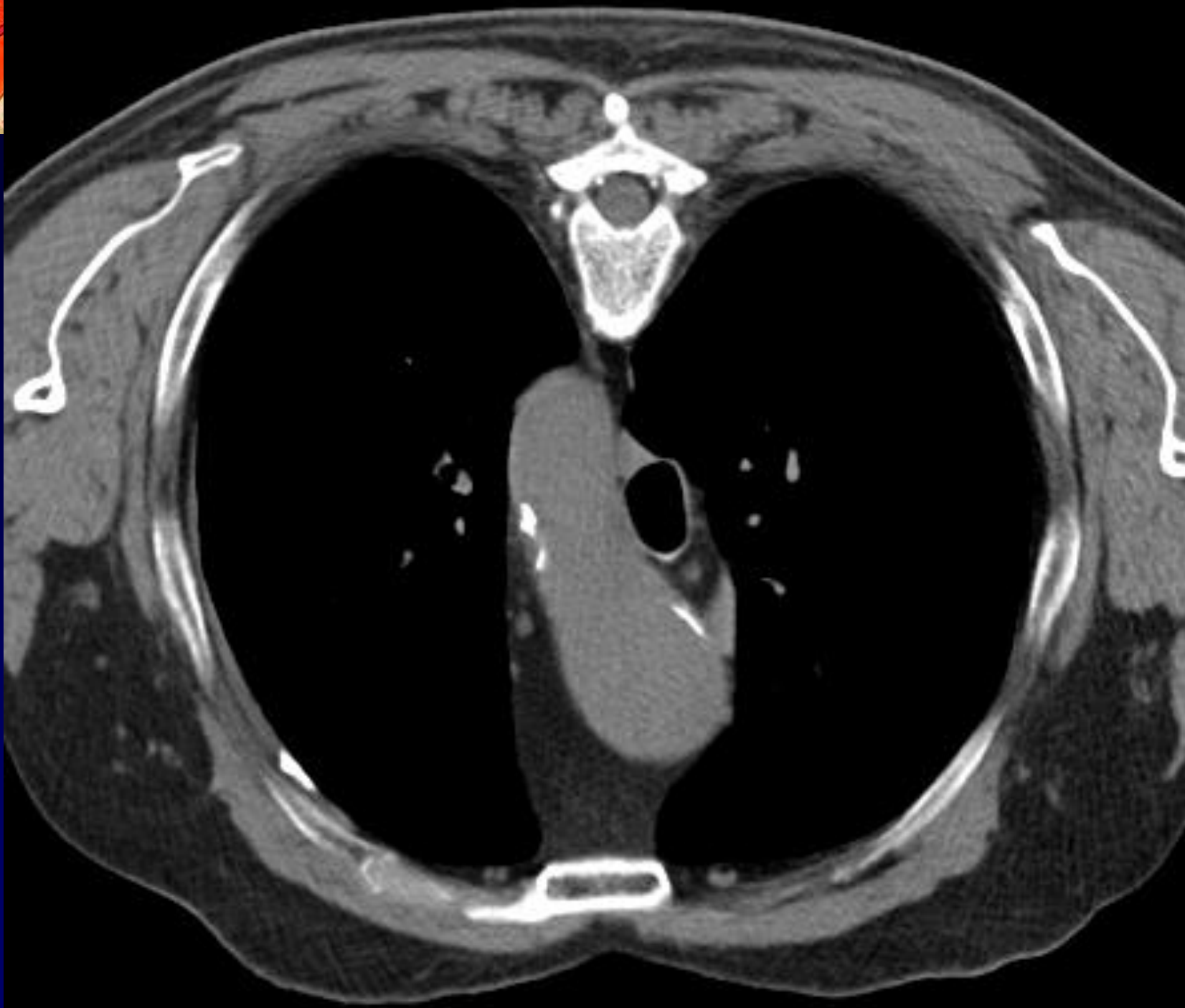

Diagnostic ?



Diagnostic

Plaques pleurales calcifiées

Plaques pleurales non calcifiées



Témoins d'exposition à l'amiante



Diagnostic

Micronodules = Granulomes

Épaississement des septas intra lobulaires



**Témoins d'asbestose
(localisation pulmonaire)**



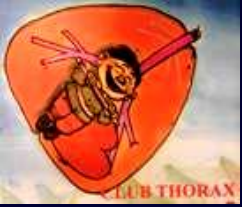

Evolution-Discussion-Point fort

Procubitus d'emblée
Sans injection

